

Diagnosing hemodynamic instability in the comatose patient

Sébastien Latulippe, MD · Martin Girard, MD ·
André Denault, MD

Received: 25 June 2009 / Accepted: 30 October 2009 / Published online: 24 December 2009
© Canadian Anesthesiologists' Society 2009

The purpose of these Rounds is to illustrate how bedside echocardiography allows the clinician to rapidly determine the mechanism of hemodynamic instability, which may be multifactorial in patients presenting with loss of consciousness. Consent to publish the accompanying images was obtained from the Research Ethics Board of the Montreal Heart Institute.

A young Caucasian woman was transferred to the emergency department after she was found unconscious in her car. Her medical history was unremarkable with no illicit drug use, and her initial blood pressure was 80/60 mmHg with a heart rate of 100 beats · min⁻¹. Cardiopulmonary auscultation revealed bilateral crackles, and her oxygen saturation was 90% on room air. Since she was unable to protect her airway, the woman's trachea was rapidly intubated. The chest radiograph showed pulmonary edema (Fig. 1a), and the

end-tidal CO₂ after tracheal intubation was 20 mmHg. The initial electrocardiogram demonstrated normal sinus rhythm, inverted T waves, and ST segment depression in leads II, III, and AVF. Mild elevation of troponin I was also noted.

Brain computed tomography showed evidence of diffuse subarachnoid hemorrhage (SAH) (Fig. 1b), and cerebral angiography showed an aneurysm at the bifurcation of the right internal carotid artery. The patient was transferred to the operating room for aneurysm clipping. Due to persistent hypotension despite increasing doses of vasopressors, a pulmonary artery catheter was inserted and her pulmonary artery pressure was elevated (Fig. 2 and Video #1, available as Electronic Supplementary Material). Upon opening of the dura mater, severe swelling was noted. After stabilization, the neurosurgeons successfully clipped the aneurysm and the patient was then transferred to the intensive care unit (ICU).

In ICU, because of the patient's persistently high vasopressor requirements, a transesophageal echocardiographic exam (TEE) was performed to assess her cardiac function, which showed preserved left ventricular basal function but mid-ventricular hypokinesia with apical systolic ballooning (Fig. 3 and Video #2, available as Electronic Supplementary Material) and apical right ventricular involvement (Video #3, available as Electronic Supplementary Material). No left ventricular outflow tract (LVOT) obstruction was observed. The patient's diastolic function was also abnormal (Fig. 4). This scenario is typical of Tako-Tsubo syndrome, a stress-related cardiomyopathy. Following supportive therapy, the patient's cardiac function recovered completely one week after her ICU admission. She was discharged with only mild cognitive deficits.

Up to 10% of patients with SAH present with pulmonary edema.¹ This was formerly known as "neurogenic pulmonary edema", suggesting a non-cardiogenic origin and

Electronic supplementary material The online version of this article (doi:10.1007/s12630-009-9218-3) contains supplementary material, which is available to authorized users.

S. Latulippe, MD
Department of Anesthésie, Université de Sherbrooke,
Sherbrooke, QC, Canada

M. Girard, MD
Department of Anesthésiologie, Centre Hospitalier de
l'Université de Montréal, Montreal, QC, Canada

M. Girard, MD · A. Denault, MD
Division of Critical Care, Department of Medicine, Centre
Hospitalier de l'Université de Montréal, Montreal, QC, Canada

A. Denault, MD (✉)
Department of Anesthesiology, Montreal Heart Institute
and Université de Montréal, 5000 Bélanger Street,
Montreal, QC H1T 1C8, Canada
e-mail: andre.denault@umontreal.ca; denault@videotron.ca

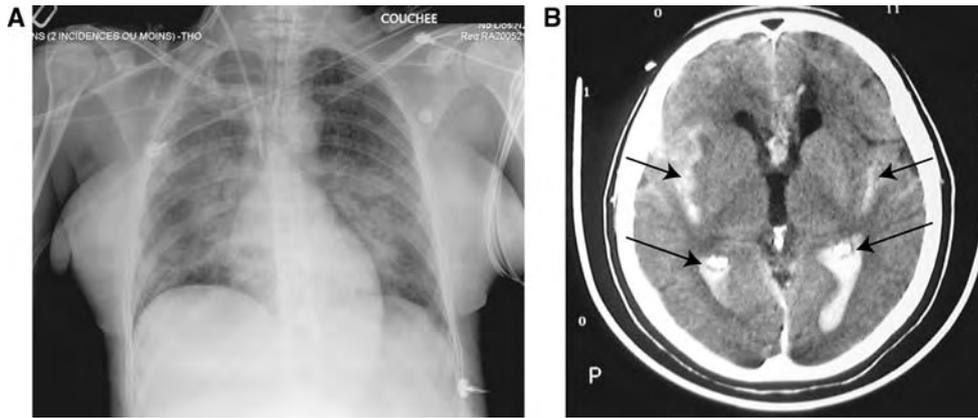

Fig. 1 **a** Chest radiograph showing diffuse pulmonary edema in a patient with sub-arachnoid hemorrhage. **b** Axial computed tomography. There is evidence of bleeding in the ventricles, mostly in the dependent areas (arrow)

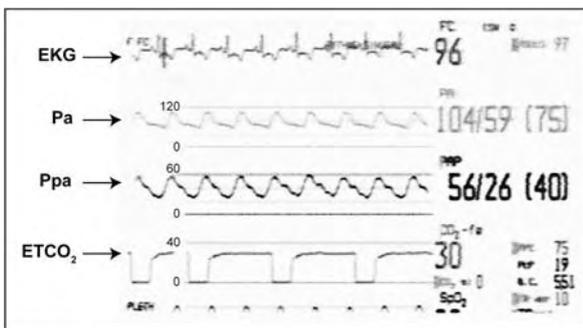

Fig. 2 Hemodynamic waveforms in a patient with sub-arachnoid hemorrhage. Significant pulmonary hypertension is present despite a medical history free from any cardiac disorder. *EKG* electrocardiogram; *ETCO₂* end-tidal carbon dioxide; *Pa* arterial pressure; *Ppa* pulmonary artery pressure (Video #1, available as Electronic Supplementary Material)

altered pulmonary vascular permeability. However, newer studies now incriminate LV systolic and/or diastolic dysfunction as the major mechanisms responsible for the development of pulmonary edema. Likely reflecting some form of acute myocardial injury, a raised cardiac troponin level is a good indicator of an at-risk patient.²

Cardiac dysfunction observed in SAH is part of a larger family of cardiomyopathies now called stress-related cardiomyopathies,³ and extensive overlap exists between its various members. In fact, this case is more typical of Tako-Tsubo syndrome than of SAH-related cardiac dysfunction. Other stress-related cardiomyopathy syndromes have been described in a range of circumstances, e.g., following the use of cocaine, in patients with pheochromocytoma, in multiple trauma patients, in organ donors, and in various

Fig. 3 Transgastric apical view (a, b) and mid-esophageal five-chamber view (c, d) in a patient with sub-arachnoid hemorrhage. *Ao* aorta; *LA* left atrium; *LV* left ventricle; *RA* right atrium; *RV* right ventricle (Videos #2 and #3, available as Electronic Supplementary Material)

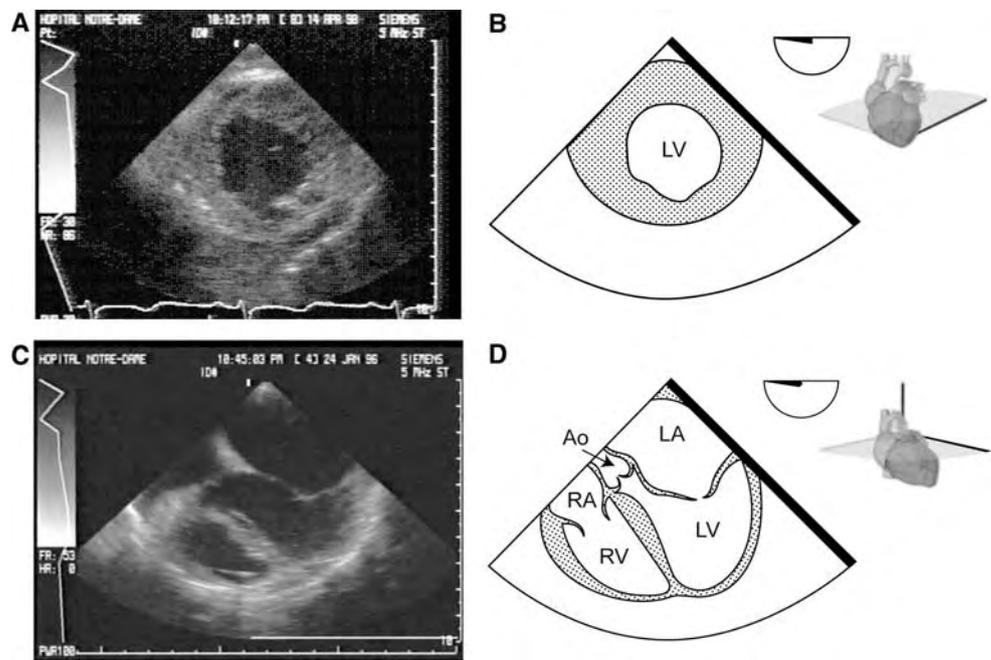

Fig. 4 Transmitral flow (TMF) (a) and pulmonary venous flow (PVF) (b) in a patient with subarachnoid hemorrhage. The early (E) velocity and atrial (A) velocity ratio is significantly increased. The atrial reversal (AR) velocity is higher than the systolic (S) and diastolic (D) velocities. These Doppler velocity patterns are abnormal and consistent with filling abnormalities or diastolic dysfunction

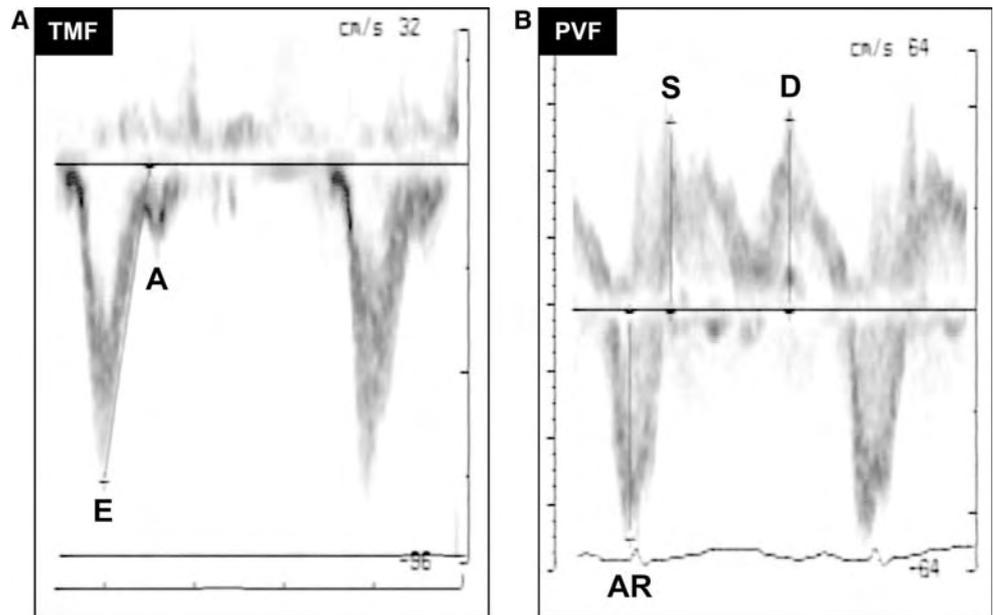

Fig. 5 Hemodynamic instability in an elderly woman with stress-induced cardiomyopathy after acute perforation of the duodenum. The transgastric view using M-mode and 2D speckle strain show the typically preserved basal function (a, b) with progressive reduction in wall motion and strain rate at the mid-papillary level (c, d) and at the apex (e, f). The patient’s cardiac function recovered completely the following week (Video #4, available as Electronic Supplementary Material)



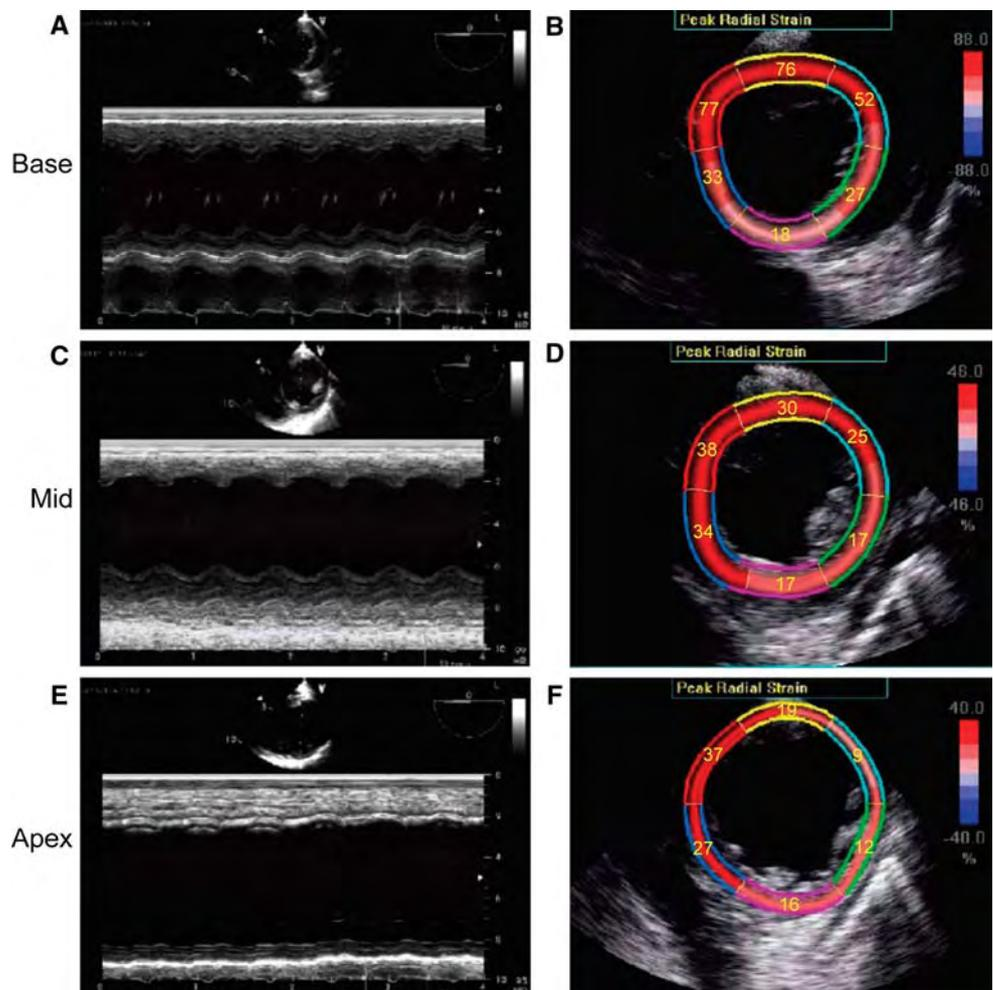

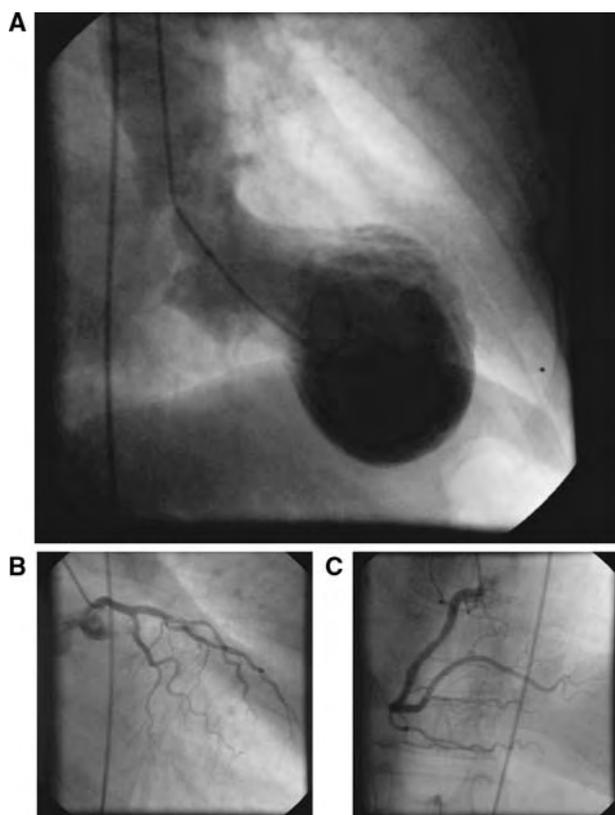

Fig. 6 Left ventriculography in a patient with stress-induced cardiomyopathy (Tako-Tsubo syndrome). Note the apical dilatation (a) with normal left (b) and right (c) coronary arteries (Courtesy of Dr. Carl Chartrand) (Video #5, available as Electronic Supplementary Material)

situations in which a physical or psychological stressor was present.³

Tako-Tsubo syndrome is also known as transient LV apical ballooning, broken heart syndrome, and amputa cardiomyopathy. Its clinical, electrocardiographic, and echocardiographic features mimic myocardial infarction. Peculiarly, postmenopausal women seem to be particularly at risk of developing this syndrome. Echocardiographic features include LV systolic and diastolic dysfunction. However, the territory involved extends beyond a single epicardial vascular distribution and in the absence of significant coronary artery disease. Typically, the Tako-Tsubo syndrome involves the apex and the mid-portion of the left ventricle. The basal sparing feature is easily demonstrated using two-dimensional mode strain imaging (Fig. 5 and Video #4, available as Electronic Supplementary Material) or ventriculography (Fig. 6 and Video #5, available as Electronic Supplementary Material). In 25% of cases, the right ventricle can be involved.⁴ Atypical forms have also been described with rare descriptions of basal LV involvement.⁵ Specific diagnostic criteria have been proposed by Prasad *et al.*⁶ When in doubt, coronary angiography is indicated to rule out any obstructive coronary disease.

The hospital mortality of Tako-Tsubo syndrome is 1.5%. However, severe complications, such as free wall rupture, life-threatening arrhythmia, and wall thrombus formation have been observed. These complications likely account for a portion of the sudden deaths that occur in

Fig. 7 Pressure–volume relationships from the base to apex. In patients with Tako-Tsubo syndrome, the function of the left ventricle (LV) in the basal region is preserved (a), but it can become hyperdynamic and associated with left ventricular outflow tract obstruction (b). The mid-portion of the LV will gradually become abnormal (c, d), and the apical LV will dilate (e, f). Systolic dysfunction will be the predominant mechanism of hemodynamic instability in this region. RV right ventricle. The dotted line represent the changes observed in Tako-Tsubo syndrome



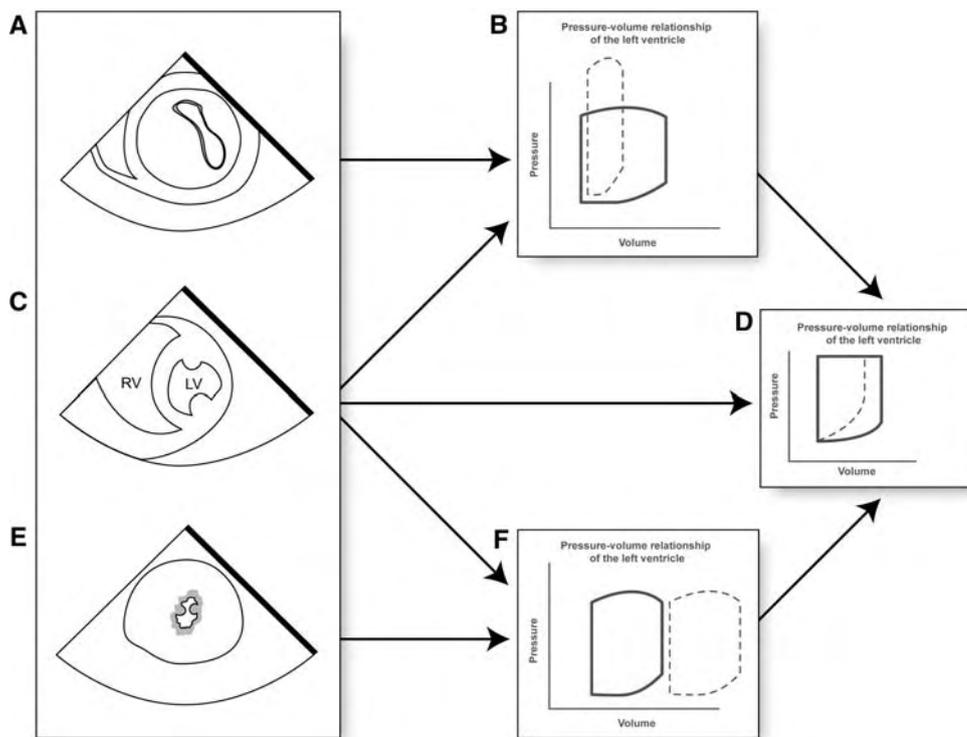

12% of patients with SAH; in fact, 92% of these patients suffer from pulmonary edema.⁷ Complete recovery is the norm and can be expected over the subsequent days or weeks. Treatment is supportive. In cases of hemodynamic instability, a complete echocardiographic assessment is the most effective and safest way to initiate and follow therapy. In cases of severe LV systolic dysfunction, inotropes may be tried. Caution should be exercised, as the preserved basal function can predispose to LVOT obstruction (Fig. 7). A short half-life inotropic agent, such as dobutamine, is thus preferred and should be carefully up-titrated. In all cases, close echocardiographic monitoring is required. Should additional supportive measures be necessary, use of intra-aortic balloon counterpulsation has been described.

In conclusion, echocardiography is a powerful noninvasive diagnostic tool, particularly in an unconscious patient, which helps in the diagnostic, monitoring, and response to therapy of hemodynamic instabilities. Nowadays, the Tako-Tsubo syndrome is more frequently recognized in different clinical situations with the use of echocardiography. Tako-Tsubo syndrome mimics the clinical presentation of a myocardial infarct, but with a blank coronarography and distinctive images seen at the echocardiography. Due to its pathophysiology, the possible right ventricular implication and potential LVOT obstruction must be kept in mind.

Competing interests None declared.

References

1. Lee VH, Connolly HM, Fulgham JR, Manno EM, Brown RD Jr, Wijdicks EF. Tako-tsubo cardiomyopathy in aneurysmal subarachnoid hemorrhage: an underappreciated ventricular dysfunction. *J Neurosurg* 2006; 105: 264–70.
2. Parekh N, Venkatesh B, Cross D, et al. Cardiac troponin I predicts myocardial dysfunction in aneurysmal subarachnoid hemorrhage. *J Am Coll Cardiol* 2000; 36: 1328–35.
3. Bainbridge D, Cheng D. Stress-induced cardiomyopathy in the perioperative setting. *Can J Anesth* 2009; 56: 397–401.
4. Haghi D, Athanasiadis A, Papavassiliu T, et al. Right ventricular involvement in Takotsubo cardiomyopathy. *Eur Heart J* 2006; 27: 2433–9.
5. Pilgrim TM, Wyss TR. Takotsubo cardiomyopathy or transient left ventricular apical ballooning syndrome: a systematic review. *Int J Cardiol* 2008; 124: 283–92.
6. Prasad A, Lerman A, Rihal CS. Apical ballooning syndrome (Tako-Tsubo or stress cardiomyopathy): a mimic of acute myocardial infarction. *Am Heart J* 2008; 155: 408–17.
7. Lee VH, Oh JK, Mulvagh SL, Wijdicks EF. Mechanisms in neurogenic stress cardiomyopathy after aneurysmal subarachnoid hemorrhage. *Neurocrit Care* 2006; 5: 243–9.